https://doi.org/10.21608/zumj.2021.87243.2294

Volume 29, Issue 4, Jully 2023

Manuscript ID ZUMJ-2107-2294 (R2)

DOI 10.21608/zumj.2021.87243.2294

#### **ORIGINAL ARTICE**

# Hysteroscopic Endometrial Resection and Insertion of Levonorgestrel Intrauterine Device (LNG-IUD) as a Fertility Preserving Procedure in Young Females with Atypical Endometrial Hyperplasia

# Amr Abd-Almohsen Alnemr<sup>1</sup>, Mohamed Ali Alabiad<sup>2\*</sup>, Islam Mohamed Magdi Ammar <sup>1</sup>

- <sup>1</sup> Obstetrics and Gynaecology Department, Faculty of Medicine, Zagazig University, Zagazig, Egypt
- <sup>2</sup> Pathology Department, Faculty of Medicine, Zagazig University, Zagazig, Egypt

## \*Corresponding author:

Name: Mohamed Ali Alabiad Pathology Department, Faculty of Medicine, Zagazig University, Zagazig, Egypt

#### Email:

Maabyad@medicine.zu.edu.eg

Submit Date 2021-07-24 14:21:33 Revise Date 2021-11-04 11:51:59 Accept Date 2021-12-06

#### **ABSTRACT**

**Background:** The conservative management of atypical endometrial hyperplasia (AEH) using different management strategies will be important in females who want to conceive. However, complete data were lacking regarding selection criteria of the patients, optimal therapeutic strategies, and follow-up periods. The aim of this study was to evaluate feasibility, safety, effectiveness, fertility, and long-term outcomes of hysteroscopic endometrial resection in combination with Levonorgestrel Intrauterine Device (LNG-IUD) as fertility-sparing strategies of management of premenopausal young females with AEH. Methods: We prospectively evaluated clinical files of 35 patients with AEH who underwent hysteroscopic resection of the lesion with insertion of LNG-IUD. LNG-IUD maintenance in its site was made for 12 months then removal of it was made for women with complete response (CR) then they were allowed to conceive naturally. Patients with recurrent, progressive, or resistant disease will undergo definitive surgical management by total hysterectomy and bilateral salpingoophorectomy. **Results:** We found that about 31 (88.5%) patients achieved and maintained a CR and LNG-IUD removed. 20 out of the 31 patients (64.5%) who had removed LNG-IUD became pregnant after natural conception in the following twelve

months. 13 (65%) babies were born by Caesarean section at 39 weeks of gestation, and seven (35%) were born at term spontaneously. We found no recurrence in the 24 months of follow-up. **Conclusions:** We showed that combination of hysteroscopic superficial endometrial resection followed by insertion of LNG-IUD was considered safe and effective management procedure for young females with AEH who desired to preserve their fertility due to



negligible progression and recurrence rates with accepted pregnancy and life births rates. **Keywords:** Atypical endometrial hyperplasia, Fertility sparing, Hysteroscopic resection, LNG-IUD

## INTRODUCTION

Indometrial intra-epithelial neoplasia (EIN) with atypia has been considered a premalignant lesion as within few years it progresses to endometrial carcinoma (EC) in about 30% of cases [1]. EC is the commonest gynaecologic malignancy in Western countries and its incidence was rabidly increasing in Eastern countries [2]. The standard treatment for women diagnosed with atypical endometrial hyperplasia or EC is a total hysterectomy with bilateral salpingo-oophorectomy. Although most cases were diagnosed after

menopause, EIN and EC were diagnosed in a large number of premenopausal young nulliparous women who need to get pregnant [3], so it will be important to provide fertility-sparing treatment options for EIN to them in addition to informing them about the radical treatment options.

Fertility-sparing treatment was primarily showed by Kistner [4] where he described successful treatment of 7 cases of EIN with progestins without the need for radical management and one patient in his report got pregnant. A hysteroscopic resection of diseased endometrium in combination with GnRH

Alnemr, A.,et al 994 | Page

agonist was described by Jadoul and Donnez demonstrated in 2003 as a fertility sparing technique which provided good feasibility, fertility, and safety [5].

Recently systemic medical treatment using oral progestins in high doses or levonorgestrel-releasing intra-uterine device (LNG-IUD), gonadotropin-releasing hormone agonist, oral contraceptives, letrozole and tamoxifen in addition to surgical resection of the lesion were considered the currently used fertility sparing strategies of management of EIN or early-stage EC [3, 6, 7].

It was previously described that about 10 % of young patients with AEH might have foci of EC or a synchronous cancer [8], so a hysteroscopic uterine and abdominal exploration with resection and biopsies from any suspicious lesion from the endometrium or ovaries under direct vision should be done to exclude uterine cancer and extra-uterine disease [9].

The conservative management of EH using different management strategies will be important in females who want to conceive. However, complete data were lacking regarding selection criteria of the patients, optimal therapeutic strategies, and follow-up periods.

The aim of this study was to evaluate feasibility, safety, effectiveness, fertility, and long-term outcomes of hysteroscopic endometrial resection in combination with LNG-IUD as fertility-sparing strategies of management of premenopausal young females with AEH.

#### **METHODS**

We prospectively evaluated clinical files of 35 patients with AEH treated in Obstetrics and Gynaecology Department, Faculty of Medicine, Zagazig University in the period between March 2012 and December 2017. We collected forty patients aged 20–40 years (mean age was 33.5 years) diagnosed with AEH who wanted to preserve their fertility. About 35 patients had AEH without EC; we excluded 3 patients with EC and 2 patients with both EC and AEH as they underwent definitive surgery. Inclusion criteria were nulliparous patients between 20 and 40 years with a sure diagnosis of AEH who desired to conceive and preserve their fertility regardless informed liability of malignant transformation or oncological risk, while females older than 45 years with a sure diagnosis of EC with uterine infiltration and patients with extrauterine spread or synchronous malignancy were excluded. Cases with post-operative intra uterine synechiae, cases with preterm labour and cases with placental abnormalities were also excluded from the study. In addition, cases with fetal or maternal problems were excluded from the study because these points were away from our main point of research which is recurrence free and survival free rates.

We have informed the 35 patients included in the study that fertility-sparing management was not the standard one and that the gold standard for their condition was hysterectomy. Hysteroscopy assisted endometrial diagnostic biopsy was carried out. We found thickened irregular endometrium with focal polypoid areas which made us suspect the possible presence of Endometrial hyperplasia with atypia.

The designed fertility-sparing management strategies in our study: First we performed hysteroscopic resection of the grossly apparent exophytic lesions (specimen 1), second, we removed muscle layer below the lesion (specimen 2), and third we removed endometrium away from the lesion by about 5-6 mm superficially and preserving the basal layer (specimen 3). Then we obtained multiple random endometrial biopsies leaving the basal layer. In case of confirmation of EC in any specimen; the patient was excluded. In patients with histological confirmation of AEH in specimen 1 with free specimen 2 and 3 we considered for hysteroscopic resection as a definitive management, and we inserted the LNG-IUD. All hysteroscopic operative procedures were performed by expert gynaecologic surgeons under loco-regional or general anaesthesia.

We acquired a confidential letter from the head of endoscopic unit and the head of the department proving performing this study. The cervix was dilated by Hegar's dilator to 10 mm then introduction of a 26-27 Fr bipolar resectoscope with  $0^{\circ}$ - $12^{\circ}$  lens was done. Distention of the uterus with normal saline was done then a cutting loop electrode of 4-5-mm was used.

Assessment of therapy outcomes: We classified oncologic outcomes into; complete response (CR) which was defined by absence of any pre-management disease, partial response (PR) which was defined as AEH regression to hyperplasia without atypia, stable disease (SD) which was defined as pre-management disease persistence and progression (P) which means progression of AEH to EC. We considered occurrence of AEH after CR as relapse (R).

Alnemr, A.,et al 995 | Page

LNG-IUD maintenance in its site was made for 12 months then removal of it was made for women with CR then they were allowed to conceive naturally. Assessment of the reproductive outcome was made by successful pregnancy occurrence and outcomes which were subdivided into full term or preterm by gestational age, additionally adequate monitoring to patients was performed to detect abnormal placental conditions in pregnant women. Patients with recurrent, progressive or resistant disease will undergo definitive surgical management hysterectomy bilateral by total and salpingoophorectomy.

Patients with complete absence of the disease who achieved CR were monitored carefully, allowed to conceive, and underwent diagnostic hysteroscopic endometrial biopsy every 3 months until occurrence of pregnancy. After pregnancy and delivery, hysteroscopic endometrial sampling was performed every 3 months until a second pregnancy occurred. If recurrence of the disease or progression occurred at any time or the patients completed their families or become old to get pregnant definitive surgery was performed.

Written informed consent was obtained from all included patients, the study was approved by the research ethical committee of the Faculty of Medicine, Zagazig University. The study was done according to The Code of Ethics of the World

Medical Association (Declaration of Helsinki) for studies involving humans.

Statistical analysis was done by using Statistical Package for the Social Sciences (SPSS) statistical software (version 23.0; SPSS Inc, Chicago, IL). Mann-Whitney U tests was used to compare between continuous variables. Pearson's  $\chi 2$  and Fisher's exact tests were used for comparing between categorical variables. Survival curves were performed analysed and compared using Kaplan-Meier method and log-rank test. P value of p<0.05 was considered statistically significant.

#### **RESULTS**

Out of the 35 included AEH patients, 31 (88.5%) achieved a CR, 1 (2.8%) had subsequent R, 2 (5.7%) showed PR, while 1 (2.8%) had SD (**Table 1, Figure 1**). Reproductive outcomes are shown in **Table 2**. The 31 patients who had achieved and maintained CR had LNG-IUD removed.

Among the 31 patients who had removed LNG-IUD, 20 patients (64.5%) became pregnant after natural conception in the following twelve months. 13 (65%) babies were born by caesarean section at 39 weeks of gestation, and seven (35%) were born at term spontaneously. No placental abnormalities or pregnancy and delivery complications occurred. We found no recurrence in the 24 months of follow-up (**Table 3**).

**Table 1:** Demographic and clinical data of included patients

	AEH	
	N=35	
Age (years):		
Mean ± SD	$33.3 \pm 8.18$	
Range	20 - 40	
Parity:		
Nulliparous	35 (100%)	
BMI:	32 [20–48]	
Smoking:		
Absent	30 (85.7%)	
Present	5 (14.3%)	
Familial cancer:		
Present	20 (57%)	
Absent	15 (43%)	
Symptoms:		
Absent	15 (43%)	
Pain	10 (28.5%)	
Bleeding	10 (28.5%)	

Alnemr, A.,et al 996 | Page

	AEH N=35
Previous abdominal Surgery: Present Absent	11 (31.4%) 24 (68.6%)
History of primary infertility Present Absent	15 (43%) 20 (57%)
Comorbid Medical Problems: Present Absent	13 (37%) 22 (62.9%)

**Table 2:** Reproductive outcome of included patients

Table 2. Reproductive outcome of meruded path	21163	
Women who maintained complete response	Histological diagnosis	AEH
at 24 months (N=31)	Mirena removed to attempt	N=22 (%)
	to conceive	
Women who attempted to conceive during	Histological diagnosis	AEH
follow-up (N=31)	Conception achieved	Yes=20 (64.5%) No=11 35.5%)
Pregnancies (N=20)	<b>Conception Method</b>	Natural=20 (100%) Assisted=0 (0%)
	Live birth achieved	Yes=20 (100%) No=0 (0%)
	Complications	Yes=0 (0%) No=20 (100%)
	<b>Abnormal Placentation</b>	Yes=0 (0%) No=20 (100%)
Deliveries (N=20)	<b>Delivery Method</b>	Spontaneous vaginal=7 (35%) Cesarean section=13 ( 65%)
	<b>Delivery Time</b>	Full term=20 (100%) Preterm=0 (0%)
	Complications	Yes=0 (0%) No=20 (100%)

 Table 3: Oncological outcome of included patients

Response to treatment:	
PD	1 (2.8)
SD	2 (5.7)
PR	1 (2.8)
CR	31 (88.5)
Relapse:	
Absent	31 (100)
Present	0 (0)
Death	
No	31 (100)
Yes	0(0)
Disease free survival:	
Median	14.5 M
Range	12 - 22 M

Alnemr, A.,et al 997 | Page

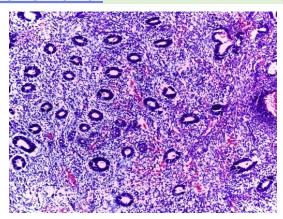

Figure 1A: Simple endometrial hyperplasia without atypia

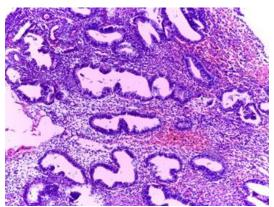

Figure 1B: Endometrial hyperplasia without atypia

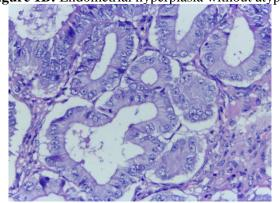

Figure 1C: Endometroid endometrial carcinoma

# **DISCUSSION**

According to results of the present study we showed that combined hysteroscopic endometrial resection followed by insertion of LNG-IUD could be considered safe, feasible and effective fertility-sparing procedure with negligible rates of recurrence or progression in young females with AEH who want to conceive. Our results were near the results of Giampaolino et al., [2] who used the same management fertility preserving procedure in both

EC of early stage and in AEH. Our results were similar to the results of former studies which used the same fertility preserving approach [10-13].

Shan et al., [14] showed high CR rate in patients with AEH managed by hysteroscopic endometrial resection followed by megestrol acetate reaching about 83.3%. More recently De Marzi et al., [12] reported a CR rate of 100% in case of patients diagnosed with AEH and managed by hysteroscopic

Alnemr, A.,et al 998 | Page

resection of the hyperplastic areas followed by hormonal therapy.

In our study all patients with AEH underwent hysteroscopic endometrial resection followed by LNG-IUD insertion, as described by Shan et al., [14] and Giampaolino et al., [2]. This technique allows removal of pathologic endometrial tissue and increases the hormonal responsiveness. Moreover, removal of the superficial diseased layer of the endometrium with basal layer preservation allowed a complete endometrial regeneration after finishing the course of hormonal therapy, so preserving females' fertility.

CR rate in our study was higher than those previously reported in females with AEH treated by only oral progesterone alone [15, 16].

Wei et al., [17] in their meta-analysis showed a relapse rate of 20% in females with AEH who were successfully managed by progestins, and the relapse rate was higher in females treated by oral progestins than in those who were treated by intrauterine released progestins.

Yang a et al., [9] showed that fertility preserving management of AEH in young females who want to get pregnant is widely accepted instead of radical surgical management because it could treat the disease successfully in addition to preserving fertility. Using progestin in high doses for a minimum of 6 months is suggested [18].

The liability to disease recurrence and progression to EC in cases of AEH could not be neglected so women underwent the fertility saving management were encouraged to get pregnant as early as possible and definitive surgical treatment is performed once they completed their family or get old to be pregnant [2, 18].

Although hysteroscopy was found to be a safe and effective diagnostic procedure of AEH and EC [19, 20], it was shown in a former study that few cases who underwent hysteroscopic EC resection had recurrence, and all the recurrences were AEH with no cancer recurrence [21].

A recent meta-analysis has compared between the most commonly used fertility preserving management modalities (high dose oral progestin only, levonorgestrel IUD combined with gonadotropin therapy, hysteroscopic resection followed by oral progestin therapy) regarding remission, recurrence, progression, and pregnancy rates. They found that although pregnancy rates were similar in all groups, the best method was hysteroscopic resection followed by IUD insertion

while oral progestin alone has the highest recurrence rate [22], and these results strengthens our findings.

Despite the proved benefits of hysteroscopic resection of pathological endometrial tissues in controlling the disease and preserving fertility with lower recurrence rates, there was still a possibility of cancer spread to the peritoneal cavity. So further studies are needed to detect benefits of such procedure and to assess how to avoid cancer spread risks.

Conclusions: We concluded that combination of hysteroscopic superficial endometrial resection followed by insertion of a LNG-IUD for 12 months was considered safe and effective management procedure for young females with AEH who desired to preserve their fertility due to negligible progression and recurrence rates with accepted pregnancy and life births rates.

Strengths of the study: Strengths were the prospective nature of the study which included adequate patients' number and that we restricted the study on only patients with AEH and we have not included EC as previous studies which decreased the selection bias and provided homogenous accurate findings.

Limitations of the study: The relatively short followup period and the absence of a control group to compare the results with. We did not evaluate occurrence of post-operative intra uterine synechiae, cases with preterm labour and cases with placental abnormalities, occurrence of fetal or maternal problems because these points were away from our main point of research which is recurrence free and survival free rates. So, larger randomized studies are needed to confirm feasibility, applicability, and safety of using fertility preserving combined treatments with taking into consideration the oncologic and reproductive benefits.

## **FUNDING**

No funds were received.

# **DECELERATION OF INTEREST**

The authors report no conflicts of interest.

#### REFERENCES

- 1. Inoue O, Hamatani T, Susumu N, Yamagami W, Ogawa S, Takemoto T, et al. Factors affecting pregnancy outcomes in young women treated with fertility-preserving therapy for well-differentiated endometrial cancer or atypical endometrial hyperplasia. Reprod Biol Endocrinol. 2016; 14:2.
- 2. Giampaolino P, Sardo AdS, Mollo A, Raffone A, Travaglino A, Boccellino A, et al. Hysteroscopic endometrial focal resection followed by levonogestrel intrauterine device insertion as a fertility sparing

Alnemr, A.,et al 999 | Page

- treatment of atypical endometrial hyperplasia and early endometrial cancer. A retrospective study. J Minim Invasive Gynecol 2018;00:1-9.
- 3. Tock S, Jadoul P, Squifflet J-L, Marbaix E, Baurain J-F and Luyckx M Fertility Sparing Treatment in Patients With Early Stage Endometrial Cancer, Using a Combination of Surgery and GnRH Agonist: A Monocentric Retrospective Study and Review of the Literature. Front. Med. 2018; 5:240.
- **4.** Kistner RW. Histological effects of progestins on hyperplasia and carcinoma in situ of the endometrium. Cancer 1959; 12:1106–22.
- **5.** Jadoul P, Donnez J. Conservative treatment may be beneficial for young women with atypical endometrial hyperplasia or endometrial adenocarcinoma. Fertil Steril. 2003; 80:1315–24.
- 6. Royal College of Obstetricians and Gynaecologists (RCOG) with the British Society for Gynaecological Endoscopy (BSGE). Management of Endometrial Hyperplasia. Green-top Guideline No. 67. RCOG/BSGE Joint Guideline. London; 2016
- Royal College of Obstetricians and Gynaecologists (RCOG). Fertility sparing treatment in gynaecological treatment. Scientific Impact Paper No. 35. RCOG. London; 2013
- 8. Evans-Metcalf ER, Brooks SE, Reale FR, Baker SP. Profile of women 45 years of age and younger with endometrial cancer. Obstet Gynecol. 1998;91:349–54
- 9. Hsiao-Chun Yang a , Ju-Chun Liu b , Fu-Shing Liu Fertility-preserving treatment of stage IA, well-differentiated endometrial carcinoma in young women with hysteroscopic resection and high-dose progesterone therapy Taiwanese Journal of Obstetrics & Gynecology 2019; 58: 90-93
- Mazzon I, Corrado G, Masciullo V, Morricone D, Ferrandina G, Scambia G. Conservative surgical management of stage IA endometrial carcinoma for fertility preservation. Fertil Steril 2010;93(4):1286-1289.
- **11.** Arendas K, Aldossary M, Cipolla A, Leader A, Leyland NA. Hysteroscopic resection in the management of early-stage endometrial cancer: report of 2 cases and review of the literature. J Minim Invasive Gynecol 2015;22(1):34-39
- **12.** De Marzi P, Bergamini A, Luchini S, et al. Hysteroscopic Resection in Fertility-Sparing Surgery for Atypical Hyperplasia and Endometrial Cancer: Safety and Efficacy. J Minim Invasive Gynecol 2015;22(7):1178-1182

- 13. Falcone F, Laurelli G, Losito S, Di Napoli M, Granata V, Greggi S. Fertility preserving treatment with hysteroscopic resection followed by progestin therapy in young women with early endometrial cancer. J Gynecol Oncol 2017;28(1):e2
- 14. Shan BE, Ren YL, Sun JM, et al. A prospective study of fertility-sparing treatment with megestrol acetate following hysteroscopic curettage for well-differentiated endometrioid carcinoma and atypical hyperplasia in young women. Arch Gynecol Obstet 2013;288(5):1115-1123
- **15.** Ohyagi-Hara C, Sawada K, Aki I, et al. Efficacies and pregnant outcomes of fertility-sparing treatment with medroxyprogesterone acetate for endometrioid adenocarcinoma and complex atypical hyperplasia: our experience and a review of the literature. Arch Gynecol Obstet 2015;291(1):151-157
- **16.** Simpson AN, Feigenberg T, Clarke BA, et al. Fertility sparing treatment of complex atypical hyperplasia and low grade endometrial cancer using oral progestin. Gynecol Oncol 2014 May;133(2):229-233
- **17.** Wei J, Zhang W, Feng L, Gao W. Comparison of fertility-sparing treatments in patients with early endometrial cancer and atypical complex hyperplasia: A meta-analysis and systematic review. Medicine (Baltimore) 2017;96(37):e8034.
- **18.** Rodolakis A, Biliatis I, Morice P, Reed N, Mangler M, Kesic V, et al. European society of gynecological oncology task force for fertility preservation e clinical recommendations for fertility-sparing management in young endometrial cancer patients. Int J Gynecol Cancer 2015;25:1258e65.
- **19.** Chang YN, Zhang Y, Wang YJ, Wang LP, Duan H. Effect of hysteroscopy on the peritoneal dissemination of endometrial cancer cells: a meta-analysis. Fertil Steril 2011;96:957e61.
- **20.** Cicinelli E, Tinelli R, Colafiglio G, Fortunato F, Fusco A, Mastrolia S, et al. Risk of long-term pelvic recurrences after fluid minihysteroscopy in women with endometrial carcinoma: a controlled randomized study. Menopause 2010;17: 511e5.
- **21.** Alonso S, Castellanos T, Lapuente F, Chiva L. Hysteroscopic surgery for conservative management in endometrial cancer: a review of the literature. Ecancermedicalscience 2015;9(1e11):505.
- **22.** Fan Z, Li H, Hu R, Liu Y, Liu X, Gu L. Fertility-preserving treatment in young women with grade 1 presumed stage IA endometrial adenocarcinoma: a meta-analysis. Int J Gynecol Cancer 2018;28:385e93.

#### To Cite:

Alnemr, A., Alabiad, M., Ammar, I. Hysteroscopic Endometrial Resection and insertion of Levonorgerstrel Intrauterine Device (LNG-IUD) as a Fertility preserving procedure in Young females with Atypical Endometrial Hyperplasia. *Zagazig University Medical Journal*, 2023; (994-1000): -. doi: 10.21608/zumj.2021.87243.2294

Alnemr, A.,et al