



Fig 3 . Prepare the Entrance



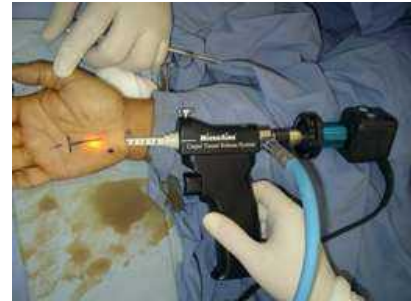

Fig. 4. Insertion of Agee machine



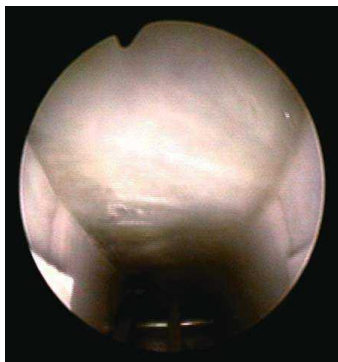

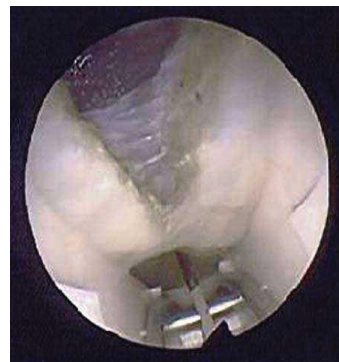

Fig 5 . Release of TCL through endoscopy