



Fig. (1S): Preserved arch of azygos vein



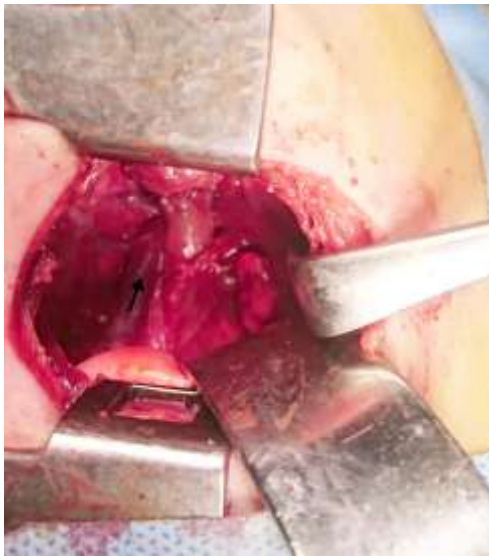

Fig. (2S): Azygos arch with a transfixation suture in place at the fistula site.



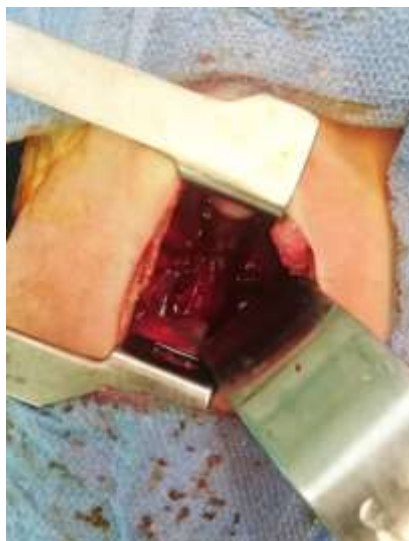

Fig. (3S): Anastomosis completed with the neo-esophagus lying medial to the preserved azygos vein.